STRUCTURE OF THE NEPHRON



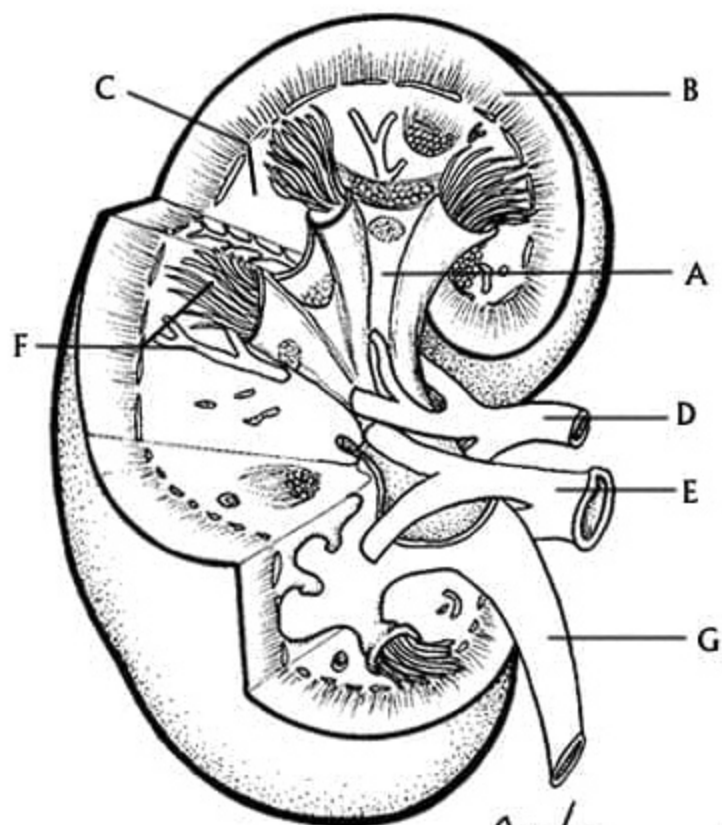

RENAL PELVIS_A
 CORTEX_B
 MEDULLA_C
 RENAL ARTERY_D
 RENAL VEIN_E
 NEPHRON_F
 URETER_G

9/4/94



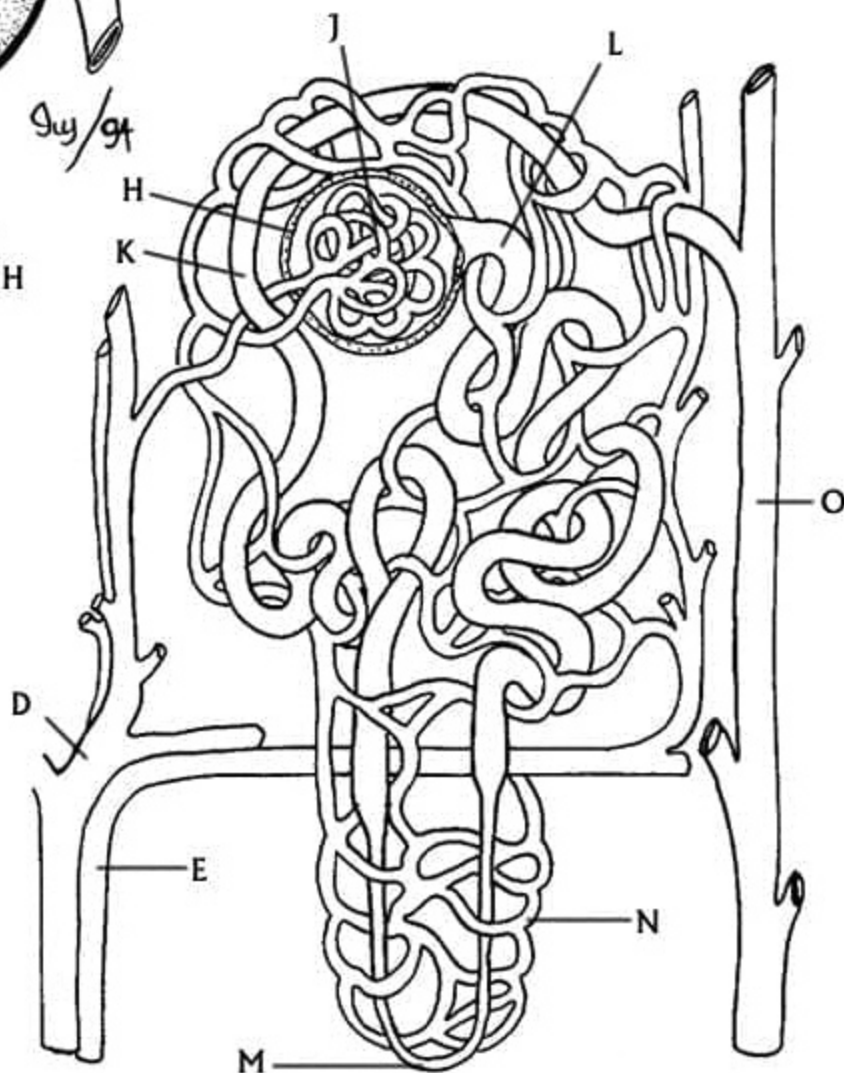

BOWMAN'S CAPSULE_H
 GLOMERULUS_I
 DISTAL TUBULE_J
 PROXIMAL TUBULE_K
 LOOP OF HENLE_L
 CAPILLARIES_M
 COLLECTING DUCT_N